







Vehicle Stiffness • Properties of vehicles... – U.S. NCAP and foreign equivalents • Stiffness of vehicles has increased to improve crashworthiness in higher speed tests – Stiffer seat backs – Very little concern for MPDC crashworthiness – No FMVSS for MPDC protection – No injury criteria for MPDC protection



- Myths, junk science, and pseudo experts
 - -- property damage is related to the risk for (and severity of) injury. It says:
 - Crashes without property damage are safe
 - Injury risk and injury severity are directly proportional to crash damage
 - More property damage equals greater injury
 - The facts: this relationship does not exist and is without a scientific basis

At low speeds, crashes can be highly elastic, resulting in proportionately greater energy transfer

- Researchers have compared crash damage to injury risk
 - Results: in the lower speed range, there is often an inverse relationship between property damage and injury potential (13-16)
 - Walz and Muser (17): "The greater the vehicular damage, the less the biomechanical loading (and the inverse)"
- Outcome studies have also failed to correlate crash damage and injury severity (18-21)
 - Radanov et al. (22) reported finding no differences in outcome between crash severity assessment groups

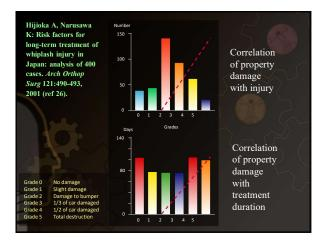

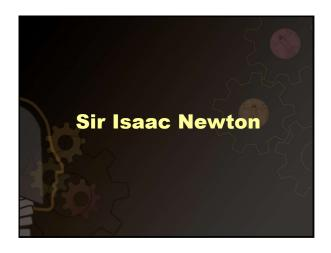

Newton's 3 Laws

- First law states that a body will remain at rest or in uniform motion unless it is acted upon by an outside force.
- This is commonly referred to the law of inertia.
- Inertia- the tendency of an object to resist changes in its state of motion.

Accelerations • 1st: Vehicle • 2nd: Torso • 3rd: Head and Cervical Spine This illustrates Newton's 1st law. This illustrates Newton's 1st law.

KI	OW!	01076	. 7	SIME
		ron's	9 J L	aws

 In the second law, Newton defines what the change in motion from his first law would be.
 The law states that if the net force acting on a body is not zero, the body will be accelerated in the direction of the net force. The magnitude of the acceleration will directly proportional to the net force and inversely proportional to the mass of the body.

F=MA

Newton's 3 Laws

- Newton's third law states that whenever a body exerts a force upon another body, the other body exerts a force of equal magnitude, in the opposite direction, on the first body.
- This is commonly termed " for every action there is an equal and opposite reaction.

 Newton's laws provide the scientific foundation for acceleration injuries.

With the exception of a small dent in the Honda's trunk lid and a broken plastic retaining clip on the front, these are all no-damage crashes.



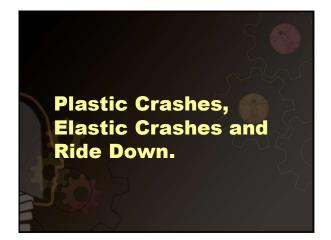

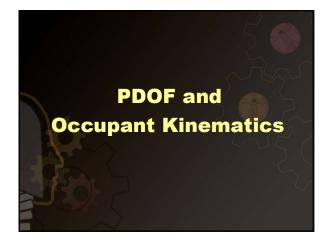

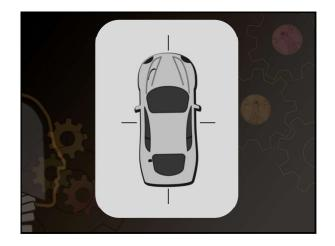

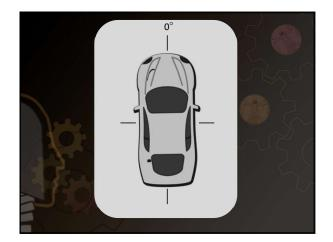

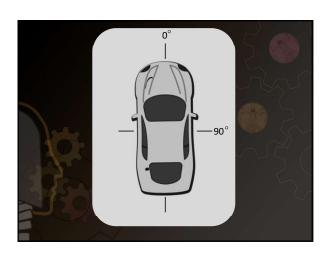

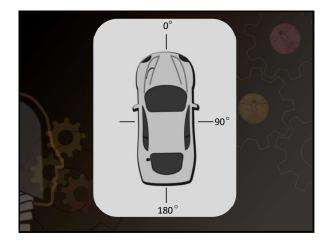

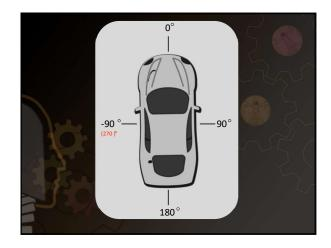

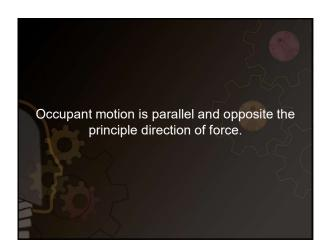

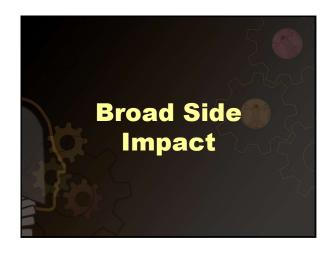

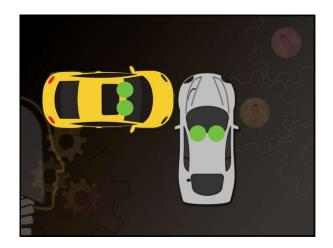

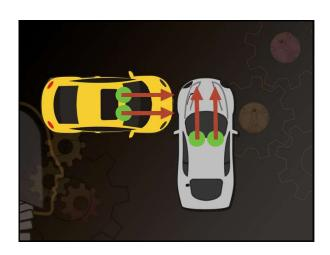

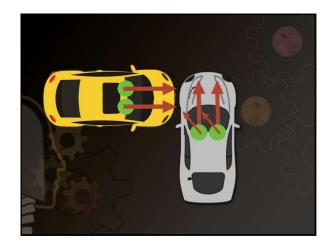

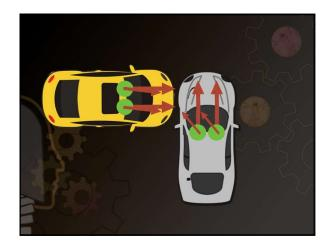

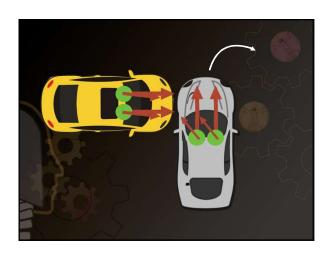

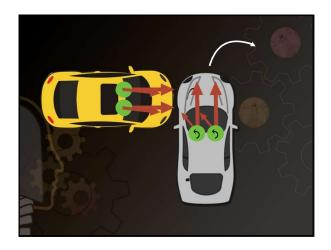

					CS

- More definitions
 - Impact velocity
 - Closing velocity (V_c) (or differential velocity)
 - Change in velocity (delta V)
 - Generally, 10 mph delta V is considered a LOSRIC
 - Above 12-15 mph delta V, spinal cord injuries can occur

Ford Tempo after mph delta V crash



Acceleration is time dependent

- Why impacts at lower speeds can be significant
 - The factor which injures the occupant is the kinetic energy of the crash converted to occupant motion (kinematics)
 - Delta V is often considered independent of crash pulseBut it is acceleration that results in injured tissues
 - Acceleration is time dependent

$$a = \frac{\Delta v}{\Delta t}$$

Acce	arati	nn ie	time d	anan	deni
ACCE			tillie u	Chell	MEII

When the duration of a crash is long, acceleration will be low (with delta V held constant)

$$a = \frac{\Delta v}{\Delta t}$$

When the duration of a crash is brief, acceleration will be high (with delta V held constant)

$$\mathcal{A} = \frac{\Delta v}{\Delta t}$$

Crash test s99-15

Subject: RH Vc: 36.9 mph delta V: 17.1 mph Head acceleration: 10.3 g

High speed, long duration, crash (36.9 mph and 17.1 mph delta V). Major property damage. Head acceleration was 10.3 g.

Impact vector: frontal w/airbag

Crash test s00-2

Subject: JH Vc: 7.8 mph delta V: 5.8 mph Head acceleration: 12.7 g Impact vector: rear

Compare to low speed, brief duration, zero damage crash. Closing speed was 7 mph (21%). Delta V was 5.8 mph (34%). Head acceleration was 12.7 g (123%). Obviously, property damage despit tell the whole story.



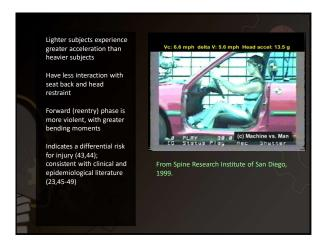

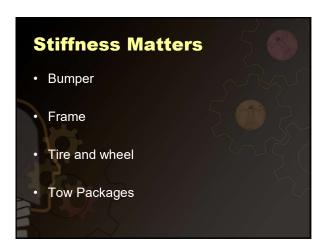

Whiplash Produces an S-Shaped Curvature of the Neck With Hyperextension at Lower Levels

JN Grauer, MM Panjabi, J Cholewicki, J Nibu, J Dvorak

- Study Design: "A bench-top trauma sled was used to apply four intensities of whiplash trauma to human cadaveric cervical spine specimens
- Measure intervertebral rotations using high-speed cinematography...
- The trauma classes were 2.5g, 4.5g, 6.5g, and 8.5g. Significance was defined at P < 0.01...

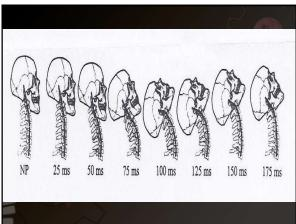

Risk Assessment

- · Important vehicle factors
 - Relative sizes of crash partners
 - Impact vector
 - Contact points
 - Property damage
 - Head restraint geometry
 - Seat; type and any resulting damage
 - Use of restraint systems; air bag deployment

5 ms 100 ms 125 ms 150 ms 175 ms	
e factors crash	

Risk Assessment • Important occupant factors – Sex – Age – Stature – Medical history – Position in vehicle – Awareness/preparedness for crash

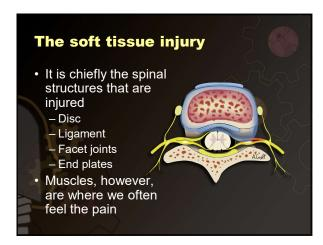

Healing Properties of Tissues It's about the blood supply Bone Muscle Ligament

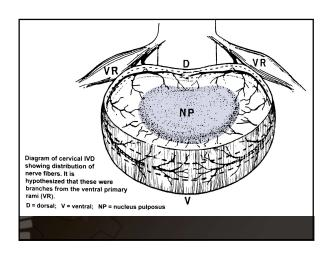

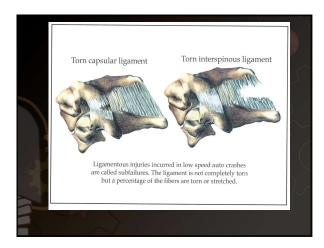

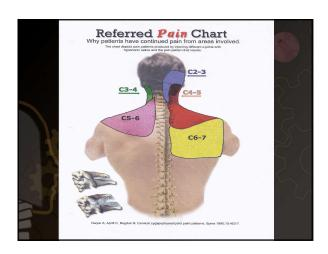

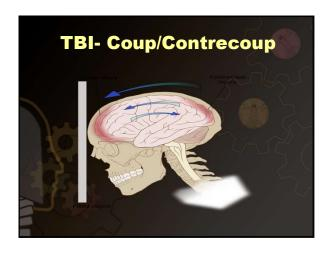

Whiplash Injury Determination With Conventional Spine Imaging and Cryomicrotomy

N Yoganandan, J F Cusick, F A Pintar, R D Rao Objective: To replicate soft tissue injuries resulting from single input of whiplash acceleration to whole human cadavers simulating vehicular rear impacts, and to assess the ability of different modes of imaging to visualize soft tissue cervical lesions.

- **Methods:** Four intact entire human cadavers underwent single whiplash acceleration (3.3g or 4.5g) loading by use of a whole-body sled...
- Results: Cryomicrotome sections identified stretch and tear of the ligamentum flavum, anulus disruption, anterior longitudinal ligament rupture, and zygopophysial joint compromise with tear of the capsular ligaments.

 Posterior column abnormalities consisted primarily of zygopophysial joint diastasis, attributed to the localized extension of the lower spine during the initial whiplash acceleration 	
The study has clearly shown that structural alterations occur to the head-neck complex as a	
result of whiplash injury.	
 These alterations do not completely lend themselves to identification by routine spine radiographs and computed tomography. 	
Mechanical Evidence of Cervical Facet Capsule Injury During Whiplash:	
A Cadaveric Study Using Combined Shear, Compression, and Extension	
Loading	
GP Siegmund, BS Myers, MB Davis, HF Bohnet, BA Winkelstein	
Study Design: A comparison of cervical	
facet capsule strain fields in cadaveric motion segments exposed to whiplash-like loads and failure loads.	
loads and failure loads.	
	-
	1
The applied forces and moments did not	
exceed those that might be expected under whiplash loading at a speed change	
of 8 km/h.	
Findings suggest that capsular ligament fibers experienced sub-catastrophic	
failures under the whiplash-like loading of	
the flexibility test.	
	-

 Suggests that markedly different clinical outcomes might occur in different individuals under otherwise similar loading conditions 	
 The risk of facet capsular ligament injury may be related more to individual 	
differences in subcatastrophic failure thresholds than to the magnitude of the loads to which an individual is exposed.	
loads to willer air ilidividual is exposed.	
5 6	-
"Today I will do what others won't, so	
tomorrow I can accomplish what others	
can't." Jerry Rice	
Jerry Rice	
× 15 (
 physiologic extension limits were exceeded at the intervertebral levels of C6-C7 and C7-T1 for all c 	
the trauma classes	
•Even though the head extension is less at 75	
milliseconds, it is accompanied by flexion in the upper levels. This flexion must be compensated	
by additional extension in the lower levels.	
hyper-extension in the lower levels at 75 milliseconds, but not at the maximum head	
extension	
	-

5	
 The reaction time to brace the spine is approximately 200 milliseconds. This is 	
longer than the time to peak trauma that	
was observed in the present study, which was less than 125 ms."	
Whiplash injuries and the potential	
for mechanical instability	
MM Panjabi, K Nibu, J Cholewicki	
The purpose of the study was to quantify	
the mechanical changes that occur in	
the cervical spine specimen as a result of	
experimental whiplash trauma.	
 There is a consensus that most whiplash patients suffer soft-tissue injuries 	
Patients with more severe injuries shows signs of	
clinical instability,determined using accepted instability criteria	
In patients with milder soft tissue injuries, these	
injuries may go undetected …, as they are not completely identified by the presently available imaging methods.	
imaging methods	
Sub failure tissue injuries explain the decreased function and pain associated with trauma.	

ranges of motion (ROM) in de- grees as measured in n speci-		n	C0-C1	C1-C2	C2-C3	C3-C4	C4-C5	C5-C6	C6-C7	
	e flexibility test: B extension, and	Intact	8	7.2 (2.5)	12.3 (2.0)	3.7 (1.2)	4.0 (2.4)	4.8 (3.1)	5.5 (2.9)	4.2 (2.6
C total (fle:	xion plus extension)	2.5 g	8	7.9 (3.0)	11.3 (2.1)	3.7 (0.7)	4.2 (1.8)	5.1 (2.7)	5.4 (1.3)	5.2 (5.0
		4.5 g		7.4 (1.4)	13.1 (1.7)	3.6 (0.8)	4.1 (1.6)	4.4 (1.9)	7.9 (2.0)	4.1 (0.7
	6.5 g	5	6.7 (1.0)	11.2 (2.1)	4.0 (0.7)	3.0 (2.4)	5.5 (2.1)	5.9 (2.7)	5.8 (1.3	
		8.5 g	5	6.9 (1.2)	13.1 (1.5)	4.1 (1.5)	4.6 (1.3)	5.2 (2.3)	8.6 (2.5)	6.5 (1.8
	10.5 g	2	6.9 (2.4)	17.1# (1.5)	3.0 (0.7)	3.0 (0.0)	4.4 (1.8)	6.4 (1.3)	4.7 (2.2	
	B Exter	nsior	n ROM							
		n	C0-C1	C1-C2	C2-C3	C3-C4	C4-C5	C5-C6	C6-C7	
		Intact	8	20.2 (4.6)	12.1 (6.5)	3.2 (0.9)	4.2 (2.7)	4.9 (1.8)	4.8 (3.1)	3.8 (2.3
	2.5 g	8	20.8 (4.0)	12.7 (6.4)	3.3 (0.9)	3.8 (3.2)	5.0 (2.5)	5.3 (2.9)	4.3 (2.8	
	4.5 g	5	23.3 (3.6)	12.9 (2.8)	3.6 (1.0)	5.8 (3.8)	5.4 (3.6)	9.6* (1.4)	4.4 (1.5	
		6.5 g	5	23.4 (2.1)	10.8 (3.1)	3.6 (0.7)	3.5 (2.2)	4.6 (1.9)	10.2* (4.2)	7.9 (4.2
		8.5 g	5	21.4 (2.9)	10.4 (4.8)	3.7 (1.0)	3.7 (0.9)	6.1 (2.2)	11.5* (4.4)	6.6 (2.5
	10.5 g	2	20.0 (0.5)	14.2 (2.6)	3.4 (1.9)	2.6 (0.5)	3.9 (2.5)	13.6* (1.7)	5.2 (3.2	
		C Total (Flexion plus Extension) ROM								
			n	C0-C1	C1-C2	C2-C3	C3-C4	C4-C5	C5-C6	C6-C7
		Intact	8	27.4 (3.7)	24.4 (5.6)	6.8 (1.4)	8.2 (4.7)	9.8 (4.0)	10.4 (5.2)	8.0 (4.3
		2.5 g	8	28.7 (4.5)	24.0 (5.9)	7.0 (1.4)	8.0 (4.6)	10.1 (3.9)	10.7 (3.9)	9.5 (7.4
		4.5 g		30.7 (4.9)	25.9 (4.3)	7.3 (1.8)	9.9 (5.4)	9.8 (5.0)	17.4* (1.7)	6.4 (4.6
		6.5 g	5	30.1 (2.8)	22.0 (4.4)	7.5 (1.0)	6.2 (4.2)	10.2 (3.3)	16.8* (6.2)	13.7 (5.4
		8.5 g	5	28.3 (4.0)	23.7 (6.3)	7.8 (2.3)	7.6 (2.7)	11.2 (4.2)	20.1* (6.7)	13.1 (4.2
P < 0.05:		10.5 g	2	26.9 (2.8)	31.3 (1.1)	6.3 (2.6)	5.5 (0.5)	8.3 (4.3)	20.0 (3.0)	9.9 (5.3

- Complete disruptions of the various anatomic elements in severe whiplash trauma is sometimes identified at the time of surgery...
- A significantly larger number of victims are subjected to less severe whiplash.
- Incomplete soft tissue injuries, which are not readily visualized even by MRI...
- long-term symptoms, may be explained on the basis of incomplete soft tissue injuries that may not easily heal.

- Sub failure injuries, soft tissues are not completely torn, but become stretched beyond their elastic limit...
- The reaction time for an unwarned victim to develop sufficient muscle force to brace the spine is approximately 200ms...This is more than twice as long as the time to the peak whiplash trauma, i.e., when there is maximum risk for injury...

Assessment	
of Accident Injuries:	
Comparison of Radiogra	aphic, MR
Imaging, Anatomic, and	Pathologic
Findings	
A Stabler Eck P Denning SD	Milz R Rartl D

Resnick, M Reiser

Purpose: To assess the ability of postmortem radiography and magnetic resonance (MR) imaging to depict occult cervical spine injuries as compared with anatomic and pathologic findings...

 Results: Eight of the 10 specimens had 28 posttraumatic lesions: three fractures, 10 facet joint capsule lesions with bleeding, five soft-tissue and ligament lesions, eight disk lesions, and two spinal cord lesions.

- "Only 11 of the 28 lesions were detected on the MR images during the initial blinded reading session
- Seventeen of the 28 lesions were detected on MR images after direct correlation with the lesions confirmed at pathologic examination.
